



Case Report A 5-Year-Old Child with a Deep Neck Abscess Complicated by Laryngeal Obstruction

Armando Di Ludovico ¹, Massimiliano Raso ¹, Paola Di Filippo ¹, Sabrina Di Pillo ¹, Roberta Zappacosta ², Giustino Parruti ³, Pasquale Zingariello ⁴, Francesco Chiarelli ¹ and Marina Attanasi ^{1,*}

- ¹ Department of Pediatrics, University of Chieti, 66100 Chieti, Italy
- ² Department of Pathology, University of Chieti, 66100 Chieti, Italy
- ³ Infectious Diseases Unit, Pescara General Hospital, 65123 Pescara, Italy
- ⁴ Department of Medical Oral Sciences, and Biotechnology, Section of Otolaryngology, University of Chieti, 66100 Chieti, Italy
- * Correspondence: marina.attanasi@unich.it

Abstract: Deep neck space infections (DNSI) are defined as infections in the potential spaces and fascial planes of the neck. We show the clinical case of a retro and para-pharyngeal abscess in a healthy 5-year-old child complicated by compression and dislocation of the larynx with marked airway caliber reduction and potentially fatal extension up to the mediastinal aditus. DNSI can occur at any age and, due to its rapid progression, requires immediate treatment in children. In healthy children, concurrent abscesses in separate neck spaces are rare. DNSI recurrence should alert the physician to the possibility of a congenital problem, and if imaging fails, laryngoscopy may be the best diagnostic technique.

Keywords: torticollis; neck pain; deep neck space infection; neck abscess



Citation: Di Ludovico, A.; Raso, M.; Di Filippo, P.; Di Pillo, S.; Zappacosta, R.; Parruti, G.; Zingariello, P.; Chiarelli, F.; Attanasi, M. A 5-Year-Old Child with a Deep Neck Abscess Complicated by Laryngeal Obstruction. *Children* **2023**, *10*, 17. https://doi.org/10.3390/ children10010017

Academic Editors: Delia Ioana Horhat and Anna Nilsson

Received: 11 November 2022 Revised: 17 December 2022 Accepted: 19 December 2022 Published: 22 December 2022



Copyright: © 2022 by the authors. Licensee MDPI, Basel, Switzerland. This article is an open access article distributed under the terms and conditions of the Creative Commons Attribution (CC BY) license (https:// creativecommons.org/licenses/by/ 4.0/).

1. Introduction

Deep neck space infections (DNSI) are defined as infections in the potential spaces and fascial planes of the neck. DNSI can occur at any age and requires prompt management in the pediatric age group because of its rapidly progressive nature. Concurrent abscess in the distinct neck spaces has rarely been reported in healthy children. Hence, we show the clinical case of a retro and para-pharyngeal abscess in an otherwise healthy 5-year-old child complicated by compression and dislocation of the larynx. Additionally, the abscess induced a marked airway caliber reduction and potentially fatal extension up to the mediastinal aditus. Additional exams were performed for a potential underlying congenital abnormality as the recurrence of DNSI in the patient's past medical history.

2. Case Report

2.1. Acute Presentation

We describe the case of a 5-year-old boy admitted to our Pediatric Department, in Chieti (Italy), due to fever and left cervical region neck pain, dysphonia, dysphagia, and odynophagia. Symptoms occurred six days prior to hospitalization. The patient was firstly treated at home without any clinical improvement with amoxicillin/clavulanate (60 mg/kg/day) for three days, then with azithromycin (10 mg/kg/day) for another three days, and with betamethasone (0.1 mg/kg/day) for one day. In his past medical history, two similar episodes, characterized by fever and left neck pain, were described: the first one at age 3 years and treated with amoxicillin/clavulanate (50 mg/kg/day) for five days with clinical improvement; the second one at 6 months before this hospitalization and was self-limited. There was no medical history of immunosuppression. There was no other medical condition or physical abnormality to be considered. Upon admission, the child showed uncomfortable conditions characterized by fever (38.2 °C), cervical pain, and

restricted cervical range of motion (Table 1: differential diagnosis in children with neck pain and torticollis). Neck swelling and abnormal head posture were not evident. Medical examination showed pharyngeal hyperemia and bilateral cervical and submandibular lymphadenopathy without neck stiffness. Vital signs were normal (heart rate: 138 beats per minute; oxygen saturation: 100% breathing room air; respiration rate: 22 breaths per minute; systolic blood pressure: 96 mmHg; diastolic blood pressure: 68 mmHg). Cardiorespiratory examination was normal. Blood exams showed neutrophilic leukocytosis (white blood cells 16,040/ μ L, neutrophils 12,410/ μ L, lymphocites 2180/ μ L, monocytes 1390/ μ L), and increased C-Reactive Protein (128.40 mg/L; normal value < 10 mg/L), but normal procalcitonin value (0.120 ng/mL; normal value: less than 0.5 ng/mL). Hemoglobin value was 13 g/dL (normal value: 11.4–14.3 g/dL). Severe acute respiratory syndrome coronavirus 2019 (SARS-CoV-2) real-time-PCR nasopharyngeal swab was negative. After the first clinical evaluation, to rule out a neck abscess, we decided to start an empirical broad-spectrum antibiotic treatment with intravenous ceftriaxone (90 mg/kg/day).

Table 1. Differential diagnosis in children presenting with neck pain and torticollis.

Disease	Diagnosis	Imaging Findings
Pharyngotonsillitis	Clinical Examination	-
Peritonsillar Abscess	Clinical Examination ± Neck Ultrasound	Complex, hypoechoic collection 5–25 mm anteromedial to the internal carotid artery
Parapharyngeal Abscess	Neck CT \pm MRI	Expansive Process, Airway Compression; Dislocation; Edema, Imbibition and Contrast Impregnation of muscles/fascial planes, "Danger Space" Involvement
Retropharyngeal Abscess	Neck CT \pm MRI	Expansive Process, Airway Compression; Dislocation; Edema, Imbibition and Contrast Impregnation of muscles/fascial planes, "Danger Space" Involvement
Acute Epiglottitis	Clinical Examination \pm Neck CT	Marked edema and thickening of the epiglottis and aryepiglottic folds with narrowing of the airway
Bacterial Tracheitis/Croup	Clinical Examination	Normal
CNS Tumor	Brain CT \pm MRI	Expansive Lesions, Cyst/Nodule, Calcifications, Necrosis, Hemorrhage
CNS Infection	Brain CT \pm MRI	Ring Enhancing Lesions, Basal Ganglia Alterations, White/Gray Matter T2 Hyperintensity
Apical Pneumonia	Clinical Examination \pm CXR	Upper Lobes Opacity
Fractures/Dislocations	Cervical X-ray (AP + LL Projection)	Irregular and Non-corticated Vertebral Line Vertebral Disk Space Widening Bilateral Interfacetal Dislocation
Neck Muscle Hematomas	Neck MRI	Soft Tissue/Muscle Swelling
Cervical Dystonia	Clinical Examination \pm EMG \pm MRI	Possible Structural Brain Alterations
Foreign Body Ingestion	CXR + Abdomen X-ray (if Radiopaque)	Radiopaque Foreign Body within Gastro-Intestinal Tract
Acute Esophagitis	History + Clinical Examination \pm Endoscopy \pm Esophageal pH Monitoring	-
Malignant Etiology	CT/MRI + Biopsy Confirmation	Expansive Lesions with Earlier and Faster Uptake of Contrast Material
Ocular Dysfunction	Eye Examination + Vision Testing	-
Temporomandibular Arthritis in Juvenile Idiopathic Arthritis	Clinical Examination	-
Kawasaki Disease	Clinical Examination	-
Autoimmune Granulomatous Diseases	Clinical Examination + Laboratory studies	-

Disease	Diagnosis	Imaging Findings
Thyroiditis	Clinical Examination + Laboratory studies + Thyroid US	Nodular lesions, nonnodular lesions
Pediatric Thyroid Cancer	History + Clinical Examination + Laboratory studies + Thyroid US + Neck CT +Fine Needle Aspiration	Solid nodules, cystic lesions, lesions with a thick irregular halo
Pneumomediastinum	Clinical Examination + CXR	Thymic sail sign, "ring around the artery" sign, tubular artery sign, double bronchial wall sign, extrapleural sign
Child abuse	History + Clinical Examination \pm CXR \pm Neck US	Bone or soft tissue lesions

Table 1. Cont.

We performed neck and brain magnetic resonance (MRI) as there was no improvement of general malaise and neck pain after 24 h of treatment. Neck MRI showed the presence of a voluminous expansive process (32 imes 25 imes 85 mm latero-lateral imes antero-posterior imescranio-caudal) in the retro and para-pharyngeal spaces with extension up to mediastinal aditus (Figure 1A). In addition, the exam showed a significant compression and dislocation to the right of the larynx (Figure 1B), with marked caliber reduction (maximum diameter of 3 mm at the level of the glottic plane). Neck MRI also showed diffuse edema imbibition, and contrast impregnation of the lateral and deep muscles, and fascial planes of the bilateral cervical region (more evident on the left) (Figure 1C), including the prevertebral fascia, the longus capitis muscle, the "danger space" (Figure 1D), and the left thyroid lobe (Figure 1E). Brain MRI was normal. Considering the MRI findings and worsening of the clinical manifestations after 36 h of intravenous antibiotic, the patient underwent the drainage of the lesion by open neck surgery. After surgery, a histological examination was carried out. Microscopic exam showed the involvement of connective muscle and thyroid cells in the suppurative process (Figure 2). No cytologic atypia was detected (Figure 2). We also investigated the thyroid function by blood exam (i.e., thyrotropin, thyroxine, antithyroglobulin, anti-thyroid peroxidase antibodies), considering the involvement of thyroid tissue in the histological sample. All those exams were normal. All cultures and additional testing performed were negative (Table 2). The patient continued the treatment with broad-spectrum antibiotics due to the involvement of the "danger space" with mediastinal extension and a high risk of developing other severe complications, although the cultural results were negative. Subsequently, ceftriaxone was replaced with meropenem (at dosage of 55 mg/kg/day ter in die—TID) and clindamycin (at dosage of 36 mg/kg/day TID) in order to provide optimal coverage for Gram-negative bacilli, anaerobes, and potentially resistant Gram-positive cocci (i.e., Methicillin-Resistant Staphylococcus aureus (MRSA)). After evaluating past medical history, clinical, and radiological findings, the presence of a deep neck space infection was considered.

The echocardiogram and chest X-ray (CXR) performed during hospitalization were normal. Neck MRI after surgery showed the reduction in retro and left parapharyngeal inflammatory collection, with residual edema imbibition of the left lateral cervical soft tissues (maximum size of $30 \times 21 \times 55$ mm) between the left thyroid space and sternocleidomastoid muscle (Figure 1F). Airway dislocation was also reduced (Figure 1F).

Six days after the abscess drainage, the child showed an important clinical improvement, with a resolution of neck pain and restored cervical mobility. After 72 h of apyrexia, intravenous administration of broad-spectrum antibiotics was discontinued (a total of 10.5 days), and oral therapy with clindamycin (at dosage of 20 mg/kg/day TID) was administered for 10.5 days. After 21 days, the patient was discharged in good general health conditions with clinical, trans-nasal endoscopy and imaging follow-up program.

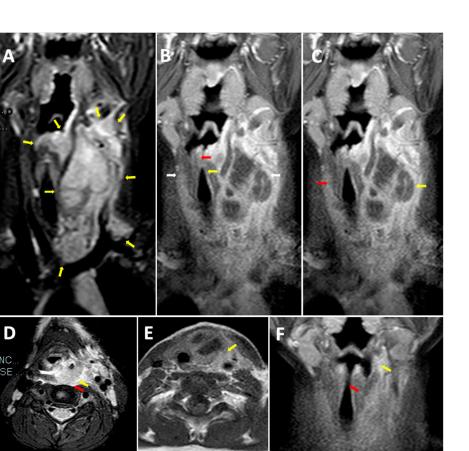

Figure 1. Neck MRI before treatment. **(A)** *Longitudinal STIR MRI scan of the neck.* Voluminous expansive process ($32 \times 25 \times 85$ mm Latero-lateral × Antero posterior × Cranio-caudal) in the retro and para-pharyngeal spaces with extension up to the mediastinal aditus. **(B)** *Longitudinal T1 MRI scan of the neck.* Compression and dislocation to the right of the larynx with marked caliber reduction (maximum diameter of 3 mm at the level of the glottic plane). **(C)** *Longitudinal T1 MRI scan of the neck.* Diffuse edema imbibition and contrast impregnation of the lateral and deep muscles and fascial planes of the bilateral cervical region (more evident on the left). **(D)** *Transverse T2 MRI scan.* Diffuse edema imbibition and contrast impregnation of the neck. Involvement of the left thyroid lobe. **(F)** *Longitudinal T1 MRI scan of the neck.* Retro and left parapharyngeal inflammatory collection with residual edema imbibition of the left lateral cervical soft tissues (maximum size of $30 \times 21 \times 55$ mm) between the left thyroid space and the sternocleidomastoid muscle. Reduction in airway dislocation.

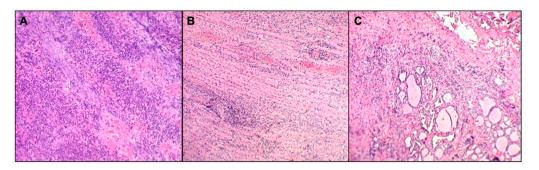

Figure 2. Histopathological image. Suppurative inflammatory process (**A**) involving neck striated muscle fibers, focally destroying and dissociating them (**B**), and thyroid tissue (**C**). Neither cellular atypia nor microorganisms were detected.

Acute Management Additional Exams	Results
Serology for Epstein-Barr virus	Negative
Serology for Cytomegalovirus	Negative
Serology for Toxoplasma gondii	Negative
Serology for Bartonella henselae	Negative
Serology for Adenovirus	Negative
Anti-streptolysin O	Negative
Pharyngeal swab for Group A Beta-Hemolitic Streptococcus	Negative
Culture for Staphylococcus Aureus	Negative
Culture for Streptococcus viridans	Negative
Culture for Escherichia coli	Negative
Culture for Klebsiella pneumoniae	Negative
Culture for Veilonella	Negative
Culture for Haemofilus influenzae	Negative
Culture for Enterobacter	Negative
Blood culture	Negative
Interferon gamma release assay (IGRA test)	Negative
Peripheral venous blood smear	Negative for blood and blood-related diseases
Investigations for recurrent neck abscesses	Results
Serum immunoglobulin level (IgM, IgA, IgG)	Normal level
B cell phenotyping profile	No humoral and B-cell immunity abnormality
T cell surface markers by flow cytometry	No cellular immunodeficiency

Table 2. Acute management additional exams and investigations for recurrent neck abscesses.

2.2. Investigations for Recurrent Neck Abscesses

One month after discharge, a third neck MRI was performed, showing the absence of para-laryngeal-tracheal fluid collections (Figures 3 and 4) and a small cyst of the right thyroid lobe of 7 mm with homogeneous fluid content. Considering the lesion localization and thyroid gland involvement, branchial arch anomalies were investigated with a laryngoscopy. Laryngoscopy showed the suspicion of a pyriform sinus fistula (PSF). Firstly, the diagnosis of PSF was not confirmed for the presence of residual inflammatory fluid collection. One month later, a second laryngoscopy was performed and the diagnosis of PSF was confirmed (Figure 5: case report timeline). Afterward, we lost the patient because the child was referred to a Pediatric Surgery Center.

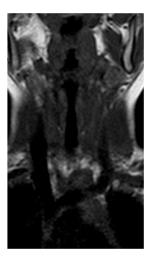

Figure 3. Longitudinal T1 MRI scan of the neck after treatment.

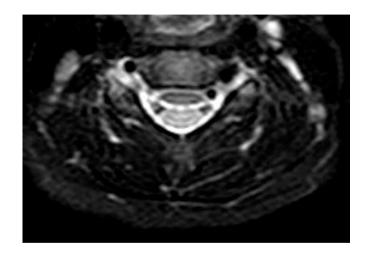

Figure 4. Transverse T1 MRI scan of the neck after treatment. Absence of para-laryngeal-tracheal fluid collections. Absence of para-laryngeal-tracheal fluid collections.

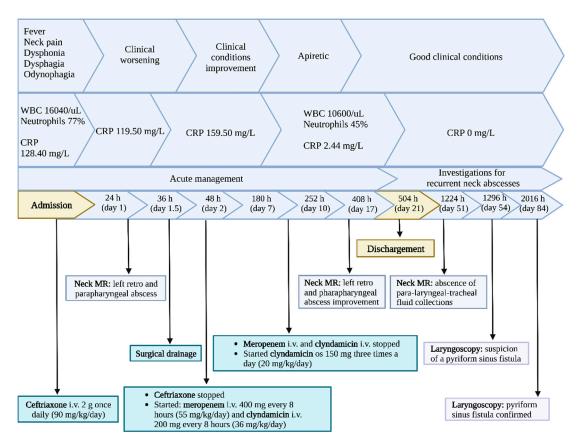

Figure 5. Case report timeline.

3. Discussion

Deep neck space infections are defined as infections in the potential spaces and fascial planes of the neck. Clinical diagnosis of DNSI in children might be difficult. Typical and atypical symptoms should be promptly recognized to define correct management and prevent severe complications. Fever, torticollis, neck pain, and odynophagia are the most typical symptoms associated with DNSI [1]. Atypical signs and symptoms can include dysphagia, sialorrhea, dysphonia, dyspnea, thoracic pain, and tongue base pain.

Our patient presented fever, neck pain, limitation of neck movements, and odynophagia as typical symptoms for DNSI, and dysphagia and dysphonia as atypical ones. Neck swelling, abnormal head posture, and neck stiffness were not evident. The diagnostic process of DNSI consists of the evaluation of clinical symptoms and signs, and imaging tests. In order to define accurate management, imaging investigation is pivotal to establish the exact anatomical extent and the potential associated complications [2].

Ultrasound (US) imaging is commonly the first used radiological imaging method when a neck infection is suspected in children. US is quick, non-invasive, free of radiation, and can be performed immediately in the emergency department [3]. It is useful to detect superficial inflammation and percutaneous drainage of superficial abscesses. However, US has low sensitivity and specificity for detecting DNSI and has a poor anatomical resolution for deep neck spaces [4].

Chest X-ray (CXR) detects soft tissue swelling, subcutaneous air, erosion of the vertebral bodies, pneumomediastinum, displacement of the air stripe, or concurrent pneumonia, although not routinely used [5]. We found no aforementioned tissue alterations at CXR performed after surgery.

The use of magnetic resonance (MRI) is limited, although it is recommended by some authors for its higher soft tissue resolution and easier identification of multiple sites involvement in the neck than contrast tomography (CT) [6]. In DNSI, MRI shows an increased tissue contrast and an hypointense to intermediate intensity T1 signal, T2 hyperintensity, restricted diffusion, and peripheral enhancement on postcontrast T1 sequences [7].

In our patient, we performed a neck MRI as a first imaging option in order to minimize radiation exposure, better define soft tissue and deep neck space involvement, and make a prompt diagnosis of the severe complications. MRI showed a large expansive process in the retro and para-pharyngeal spaces with the involvement of the mediastinal aditus.

Clinical findings and imaging investigations are paramount to reaching a prompt diagnosis and defining the correct treatment. The mainstay of deep neck space infection or abscess management is antibiotic therapy and drainage of the abscess. Empirical parenteral antibiotics should be immediately administered and then tailored to the culture when available. Initial antibiotic therapy should include either penicillin combined with a beta-lactamase inhibitor or a beta-lactamase-resistant antibiotic (i.e., ampicillin/sulbactam or ceftriaxone). If the patient appears septic, and the treatment failure or complications occur, another antibiotic should be administered to cover MRSA (i.e., clindamycin, vancomycin, or linezolid). Parenteral antibiotics should be continued until the patient is clinically stable and afebrile for at least 24 h. After a clinical improvement of the patient, it is possible to make a shift from intravenous to oral antibiotics for 14 days (i.e., amoxicillin-clavulanate or clindamycin). When vancomycin has been added to the parenteral regimen, linezolid may be used for oral therapy [8].

In our patient, a broad-spectrum antimicrobial regimen was first administered with intravenous ceftriaxone.

The evidence suggests that DNSI in children can often be successfully managed with medical therapy alone, but life-threatening complications may occur. For this reason, incision and drainage are considered to be the gold standard for most pediatric deep-neck abscesses [9,10].

Then, the surgery was performed on our patient because of the "danger space" involvement with mediastinal extension and the high risk of developing other severe complications. According to more recent evidence [11], we decided to replace ceftriaxone with meropenem and clindamycin, providing optimal coverage for Gram-negative bacilli, anaerobes, and potentially resistant Gram-positive coccis.

If not promptly recognized, recurrent DNSI can evolve into a DNS abscess. Despite the fact that the incidence of DNSI has decreased significantly in the last decades due to the wide use of antibiotics, this condition is quite common and its correct management is still challenging. DNS abscess may lead to lethal complications such as airway obstruction, aspiration pneumonia after rupturing of the abscess, vascular involvement (thrombosis of the internal jugular vein and carotid aneurysm), pericarditis, pleural empyema, mediastinitis, and sepsis [12,13].

When recurrent episodes of inflammation of the neck occur in otherwise healthy children, anatomic anomalies should also be considered as an underlying cause.

Yang et al. [14] found that the most common cause of deep neck infection in 130 patients (44 patients with age < 18 years) was a branchial cleft abnormality.

Branchial arch anomalies are disorders of embryonic development and represent 17% of pediatric neck masses. The third and fourth branchial cleft anomalies are extremely rare, being 1–4 % of all branchial anomalies [15]. The development and differentiation of branchial apparatus occur between the third and seventh weeks of gestation.

The relationship between the involvement of mediastinum in DNSI and potential pyriform sinus fistula (PSF) depends on the embryology of the branchial arches. The third or fourth branchial fistula follows a 'two-loop course', originating from the caudal end of the pyriform fossa and coursing inferiorly along the tracheoesophageal groove, posterior to the thyroid gland, into the mediastinum. Hence, it loops around the aorta (if located on the left side) or the subclavian artery (if located on the right side) [16]. This anatomical connection between the pharynx and mediastinum ("danger space") promotes the spread of the infection between these two sites.

Among several branchial cleft anomalies, the investigation of PSF in our patient was due to recurrent episodes of inflammation of the neck, thyroid gland involvement in the histological sample, and neck MRI scan. The involvement of the thyroid gland in third and fourth branchial cleft anomalies is related to the fusion of the third and fourth branchial clefts to form the pyriform sinus, an embryological event that occurs close to the thyroid gland [17].

PSF is a rare condition that commonly presents as a deep neck abscess [18]. The exact cause is still unclear and is likely related to the asymmetrical transformation of the branchial apparatus. In addition, the inflammation is commonly preceded by upper respiratory tract infections occurring repetitively in 61.1% of patients [18].

In patients with PSF, an MRI of the neck can detect a suspicious fistula tract presenting with a tunnel-like lesion or a generic thyroid gland involvement. Han et al. [19] found tunnel-like lesions between the pyriform fossa and the upper pole of the thyroid gland in 40% of patients with PSF by MRI scans; the thyroid gland was involved in 83.5% of patients.

In addition, CT of the neck could also confirm the presence and the pathway of the fistulous tract in third and fourth branchial cleft anomalies, identifying the thyroid gland involvement and excluding other neck anomalies [20]. However, its use is avoided to minimize radiation exposure.

Additionally, laryngoscopy is considered a valid diagnostic method for the diagnosis of PSF.

Bansal et al. [21] suggested that PSF could be diagnosed by laryngoscopy observing the internal opening in the pyriform fossa.

A laryngoscopy was also performed on our patient showing the presence of the internal opening of a fistulous tract in the pyriform fossa.

Compared to conventional open neck surgery, the advantages of endoscopic treatment are simpler manipulation, shorter operative time, smaller risk of surgical trauma, scar-free after operation, lower surgical cost, shorter hospital stay, and comparable efficacy. However, these endoscopic techniques greatly increase the risk of thermal damage to surrounding tissue, particularly injury of the superior laryngeal nerve and recurrent laryngeal nerve. Neck abscess incision and drainage can be performed simultaneously with this minimally invasive approach [22].

4. Conclusions

In a child with severe neck pain, uncomfortable conditions, and fever, deep neck space infections (DNSI) should always be included in the differential diagnosis. Children under 3 years of age are at high risk of developing DNSI complications. Indeed, restricted neck movement can be a sign of severe neck involvement. Delayed treatment is associated with significant morbidity and mortality. Neck imaging investigations, including contrast tomography (CT) or magnetic resonance (MRI), is needed for DNSI diagnosis. Some authors recommend MRI to better examine the soft tissues and identify the involvement of multiple anatomic sites with less radiant exposure than CT.

In case of DNSI complications, MRI is a useful diagnostic tool to define the extension of DNSI to the danger space and rule out the mediastinal involvement. The superior mediastinal involvement might be life-threatening. Therefore, the use of a long-lasting protocol of antibiotics would reduce the risk. Open-neck drainage surgery and antibiotic therapy led to the clinical improvement of our patient. Noteworthy, the description of this single case reduces the generalizability to the population of patients with this condition. Further studies are needed to better understand the correct management of those patients.

In clinical practice, the recurrence of DNSI should alert the physician of a potential underlying congenital abnormality. Laryngoscopy might be the best diagnostic tool to detect anatomic anomalies if imaging fails.

Author Contributions: All co-authors have seen and agree with the contents of the manuscript and there is no financial interest to report. A.D.L. wrote the manuscript and realized the tables and the figures. M.R. wrote the manuscript and realized the tables. P.D.F., S.D.P., R.Z., G.P., P.Z. and M.A. wrote the manuscript. F.C. and M.A. coordinated, reviewed, and approved the final version of the manuscript. All authors have read and agreed to the published version of the manuscript.

Funding: This research received no external funding.

Institutional Review Board Statement: Not applicable.

Informed Consent Statement: Informed consent was obtained from all subjects involved in the study.

Data Availability Statement: Not applicable.

Acknowledgments: Not applicable.

Conflicts of Interest: The authors declare no conflict of interest.

Abbreviations

AP	Antero-posterior
CT	Computed Tomography
CXR	Chest X-ray
DNM	Descending Necrotizing Mediastinitis
DNSI	Deep Neck Space Infection
EMG	Electromyography
ENT	Ear Nose Throat
IGRA	Interferon-Gamma Release Assays
LL	Latero-lateral
MRI	Magnetic Resonance Imaging
MRSA	Methicillin-Resistant Staphylococcus aureus
PSF	Pyriform Sinus Fistula
TID	Ter in Die
US	Ultrasound

References

- Huang, C.M.; Huang, F.L.; Chien, Y.L.; Chen, P.Y. Deep neck infections in children. J. Microbiol. Immunol. Infect. 2017, 50, 627–633. [CrossRef] [PubMed]
- Wang, B.; Gao, B.L.; Xu, G.P.; Xiang, C. Images of deep neck space infection and the clinical significance. Acta Radiol. 2014, 55, 945–951. [CrossRef] [PubMed]
- Sansone, F.; Attanasi, M.; Di Filippo, P.; Sferrazza Papa, G.P.; Di Pillo, S.; Chiarelli, F. Usefulness of Lung Ultrasound in Paediatrics Respiratory Diseases. *Diagnostics* 2021, 28, 1783. [CrossRef] [PubMed]
- Yellon, R.F.; Bluestone, C.D.; Casselbrant, M.L.; Stool, S.E.; GonzÁAlez-Valdepena, H.; Bluestone, C.D. Head and neck space infections. In *Paediatric Otolaryngology*, 24th ed.; Saunders: Philadelphia, PA, USA, 2003; pp. 1681–1701.
- Gonzalez-Beicos, A.; Nunez, D. Imaging of acute head and neck infections. *Radiol. Clin. N. Am.* 2012, 50, 73–83. [CrossRef] [PubMed]
- Wippold, F.J., 2nd. Head and neck imaging: The role of CT and MRI. J. Magn. Reson. Imaging 2007, 25, 453–455. [CrossRef] [PubMed]
- Hansen, B.W.; Ryndin, S.; Mullen, K.M. Infections of Deep Neck Spaces. Semin. Ultrasound CT MR 2020, 41, 74–84. [CrossRef] [PubMed]

- 8. Tebruegge, M.; Curtis, N. Infections related to the upper and middle airways. In *Principles and Practice of Pediatric Infectious Diseases*, 5th ed.; Long, S.S., Prober, C.G., Fischer, M., Eds.; Elsevier Saunders: New York, NY, USA, 2018; p. 208.
- Cheng, J.; Elden, L. Children with deep space neck infections: Our experience with 178 children. *Otolaryngol. Head Neck Surg.* 2013, 148, 1037–1042. [CrossRef] [PubMed]
- Carbone, P.N.; Capra, G.G.; Brigger, M.T. Antibiotic therapy for pediatric deep neck abscesses: A systematic review. Int. J. Pediatr. Otorhinolaryngol. 2012, 76, 1647–1653. [CrossRef] [PubMed]
- 11. Jain, H.; Knorr, T.L.; Sinha, V. Retropharyngeal Abscess. In *StatPearls*; StatPearls Publishing: Treasure Island, FL, USA, 2022. Available online: https://www.ncbi.nlm.nih.gov/books/NBK441873/ (accessed on 12 September 2022).
- 12. Vieira, F.; Allen, S.M.; Stocks, R.M.; Thompson, J.W. Deep neck infection. *Otolaryngol. Clin. North Am.* 2008, 41, 459–483. [CrossRef] [PubMed]
- 13. Songu, M.; Demiray, U.; Adibelli, Z.H.; Adibelli, H. Bilateral deep neck space infection in the paediatric age group: A case report and review of the literature. *Acta Otorhinolaryngol. Ital.* **2011**, *31*, 190–193. [PubMed]
- Yang, W.; Hu, L.; Wang, Z.; Nie, G.; Li, X.; Lin, D.; Luo, J.; Qin, H.; Wu, J.; Wen, W.; et al. Deep Neck Infection: A Review of 130 Cases in Southern China. *Medicine* 2015, 94, e994. [CrossRef] [PubMed]
- 15. Abbas, P.I.; Roehm, C.E.; Friedman, E.M.; Athanassaki, I.; Kim, E.S.; Brandt, M.L.; Lopez, M.E. Successful endoscopic ablation of a pyriform sinus fistula in a child: Case report and literature review. *Pediatr. Surg. Int.* **2016**, *32*, 623–627. [CrossRef]
- 16. Madana, J.; Yolmo, D.; Gopalakrishnan, S.; Saxena, S.K. Complete congenital third branchial fistula with left-sided, recurrent, suppurative thyroiditis. *J. Laryngol. Otol.* **2010**, *124*, 1025–1029. [CrossRef]
- 17. Frisdal, A.; Trainor, P.A. Development and evolution of the pharyngeal apparatus. *Wiley Interdiscip Rev. Dev. Biol.* **2014**, *3*, 403–418. [CrossRef] [PubMed]
- 18. Mou, J.W.; Chan, K.W.; Wong, Y.S.; Houben, C.H.; Tam, Y.H.; Lee, K.H. Recurrent deep neck abscess and piriform sinus tract: A 15-year review on the diagnosis and management. *J. Pediatr. Surg.* **2014**, *49*, 1264–1267. [CrossRef] [PubMed]
- Han, Z.; Tai, J.; Gao, J.; Wang, S.; Yu, T.; Peng, Y.; Ni, X. MRI in Children With Pyriform Sinus Fistula. J. Magn. Reson. Imaging 2021, 53, 85–95. [CrossRef] [PubMed]
- Chen, T.; Ge, G.; Chen, J.; Zhao, X.; Sheng, Q.; Zhu, L.; Xu, W.; Liu, J.; Lv, Z. Pyriform Sinus Fistula in Children: Preferred Imaging Modality and Risk Factors for Diagnostic Delay. *Front. Pediatr.* 2020, *8*, 575812. [CrossRef] [PubMed]
- Bansal, S.; Jaswal, A.; Gupta, A.K. Complete Pyriform Sinus Fistulas: Case Series and Review of Literature. Int. J. Head Neck Surg. 2011, 2, 134–137.
- Chen, W.; Chen, J.; Chen, F.; Wu, J.; Zhao, L.; Xu, H.; Li, X. Endoscopic coblation treatment for congenital pyriform sinus fistula in children. *Medicine* 2021, 100, e25942. [CrossRef] [PubMed]

Disclaimer/Publisher's Note: The statements, opinions and data contained in all publications are solely those of the individual author(s) and contributor(s) and not of MDPI and/or the editor(s). MDPI and/or the editor(s) disclaim responsibility for any injury to people or property resulting from any ideas, methods, instructions or products referred to in the content.