



OPEN ACCESS

EDITED BY

Marianna Criscuolo,
Agostino Gemelli University Polyclinic
(IRCCS), Italy

REVIEWED BY

Vincenzo Maria Perriello,
University of Perugia, Italy
Marika Guercio,
Bambino Gesù Children's Hospital (IRCCS),
Italy

*CORRESPONDENCE

Mauro Di Ianni
✉ mauro.diianni@unich.it

RECEIVED 04 August 2023

ACCEPTED 12 September 2023

PUBLISHED 28 September 2023

CITATION

Pennese E, Salutari P, Carriero L,
Restuccia F, De Filippis AF, De Luca G,
Giancola R, Guardalupi F, Corradi G, Fabi B,
Baldoni S and Di Ianni M (2023) Case
Report: Invasive fungal infection after
anti-CD19 CAR-T cell therapy. Implication
for antifungal prophylaxis.
Front. Immunol. 14:1272798.
doi: 10.3389/fimmu.2023.1272798

COPYRIGHT

© 2023 Pennese, Salutari, Carriero,
Restuccia, De Filippis, De Luca, Giancola,
Guardalupi, Corradi, Fabi, Baldoni
and Di Ianni. This is an open-access article
distributed under the terms of the [Creative
Commons Attribution License \(CC BY\)](https://creativecommons.org/licenses/by/4.0/). The
use, distribution or reproduction in other
forums is permitted, provided the original
author(s) and the copyright owner(s) are
credited and that the original publication in
this journal is cited, in accordance with
accepted academic practice. No use,
distribution or reproduction is permitted
which does not comply with these terms.

Case Report: Invasive fungal infection after anti-CD19 CAR-T cell therapy. Implication for antifungal prophylaxis

Elsa Pennese¹, Prassede Salutari¹, Luigi Carriero¹,
Francesco Restuccia¹, Antonio Fabio De Filippis²,
Giulia De Luca¹, Raffaella Giancola¹, Francesco Guardalupi³,
Giulia Corradi³, Bianca Fabi¹, Stefano Baldoni¹
and Mauro Di Ianni^{1,3*}

¹Hematology Unit, Department of Oncology and Hematology, Spirito Santo Hospital, Pescara, Italy,

²Thoracic Surgery Unit, Spirito Santo Hospital, Pescara, Italy, ³Department of Medicine and Aging Sciences, University of Chieti-Pescara, Chieti, Italy

CAR-T therapy has revolutionized the treatment of relapsed/refractory B-cell malignancies. Patients who are receiving such therapy are susceptible to an increased incidence of infections due to post-treatment immunosuppression. The need for antifungal prophylaxis during the period of neutropenia remains to be determined. The clinical outcome of a 55-year-old patient with relapsed/refractory DLBCL who received axicabtagene ciloleucel is described here. The patient developed CRS grade II and ICANS grade IV requiring tocilizumab, prolonged use of steroids and anakinra. An invasive pulmonary aspergillosis arose after 1 month from CAR-T reinfusion, resolved with tracheal sleeve pneumonectomy. The patient is now in Complete Remission. This case suggests that antifungal prophylaxis should be considered. We have now included micafungin as a standard prophylaxis in our institution.

KEYWORDS

CAR-T cell therapy, invasive aspergillosis, case report, immunotherapy, antifungal prophylaxis

Introduction

Therapy with chimeric antigen receptor T cells directed against the CD19 antigen (CD19 CAR-T) has substantially changed the outcomes of the patients with relapsed/refractory B-cell lymphoma (1–3). CAR T-related side effects include cytokine release syndrome (CRS) and immune effector cell-associated neurotoxicity syndrome (ICANS),

which, together with persistent neutropenia, B-cell aplasia and subsequent hypogammaglobulinemia create a period of profound immunosuppression which predisposes these patients to a high risk of infectious complications (4, 5). There is currently no strong recommendation for the use of antifungal prophylaxis in this patient setting (6). Here, we report on a 55-year-old woman with chemorefractory DLBCL who developed an invasive pulmonary aspergillosis treated and resolved surgically (7). Based on the present case we are now including antifungal prophylaxis as a standard treatment in the patient who underwent CAR-T therapy.

Case presentation

A 55 years old woman diagnosed with diffuse large B cell lymphoma (DLBCL) with multiple involvement of the right lung, had persistent disease after three prior lines of treatments, including anti-CD20 antibody, alkylating agents, anthracycline and antimetabolites. She had no other relevant past medical history, with an ECOG (Eastern Cooperative Oncology Group) Performance Status score of 1 and no organ dysfunctions including normal left-ventricular ejection fraction. She was not candidate for an autologous stem cell transplant because of refractory disease and she was referred for treatment with CD19 CAR-T cell therapy using axicabtagene ciloleucel (Figure 1A). PET/CT scan revealed a hypermetabolic activity in the right lung and within the mediastinum (Figure 1B). The patient received conditioning chemotherapy consisting of fludarabine and cyclophosphamide followed by the infusion of 144×10^6 CD3+ T cells (80.8% CD19-CAR-T positive; 3,8:1 CD4:CD8 ratio). CAR-

HAMATOTOX (HT) score was 3 (high risk) (7). Anti-viral (acyclovir 400 mg bid) and antibacterial prophylaxis (levofloxacin 750 mg/day) was performed during neutropenia ($ANC < 0.5 \times 10^9/L > 7$ days), until neutrophil recovery (day +10). On day +1, the patient developed fever with unstable cardiopulmonary function and concomitant IL-6 arising (Figure 2), which was classified as CRS grading 3 according to ASCT consensus grading (8). Patient received tocilizumab (2 doses) followed by corticosteroids (dexamethasone 10 mg every 6 hours). Starting from day +6 the patient worsened neurologically falling into a coma and allowing us to diagnose ICANS grade IV. The patient was referred to the Intensive Care Unit (ICU), and high dose of corticosteroids (methylprednisolone 100 mg daily for 3 days) and Anakinra (1000 mg daily for 7 days) were started. Brain Nuclear Magnetic Resonance showed no pathological changes. Analysis of cerebrospinal fluid (CSF) revealed the presence of T cells (4 cells/ μ l) 97.4% of which expressed the CD19 CAR construct. The presence of CAR-T in the cerebrospinal fluid was examined weekly for one month, until it was negative on day +30. At each lumbar puncture, steroids were administered. No signs of infections or lymphoma meningeal involvement was detected. Patient's neurological status improved on day 15, and she began a steroid taper. ICANS ended on day +24. PET/CT performed on day +30 showed partial response (PR) to CAR-T treatment (9) (Figure 1C). Despite that, the patients displays fever, persistent cough with an episode of haemoptoe. A bronchoscopy with bronchoalveolar lavage was positive for *Aspergillus Fumigatus*; the chest CT scan showed an invasive fungal pneumonia, with total collapse of the right middle and upper lobes of the lung. Antifungal treatment with liposomal amphotericin B was began on day +35. A subsequent



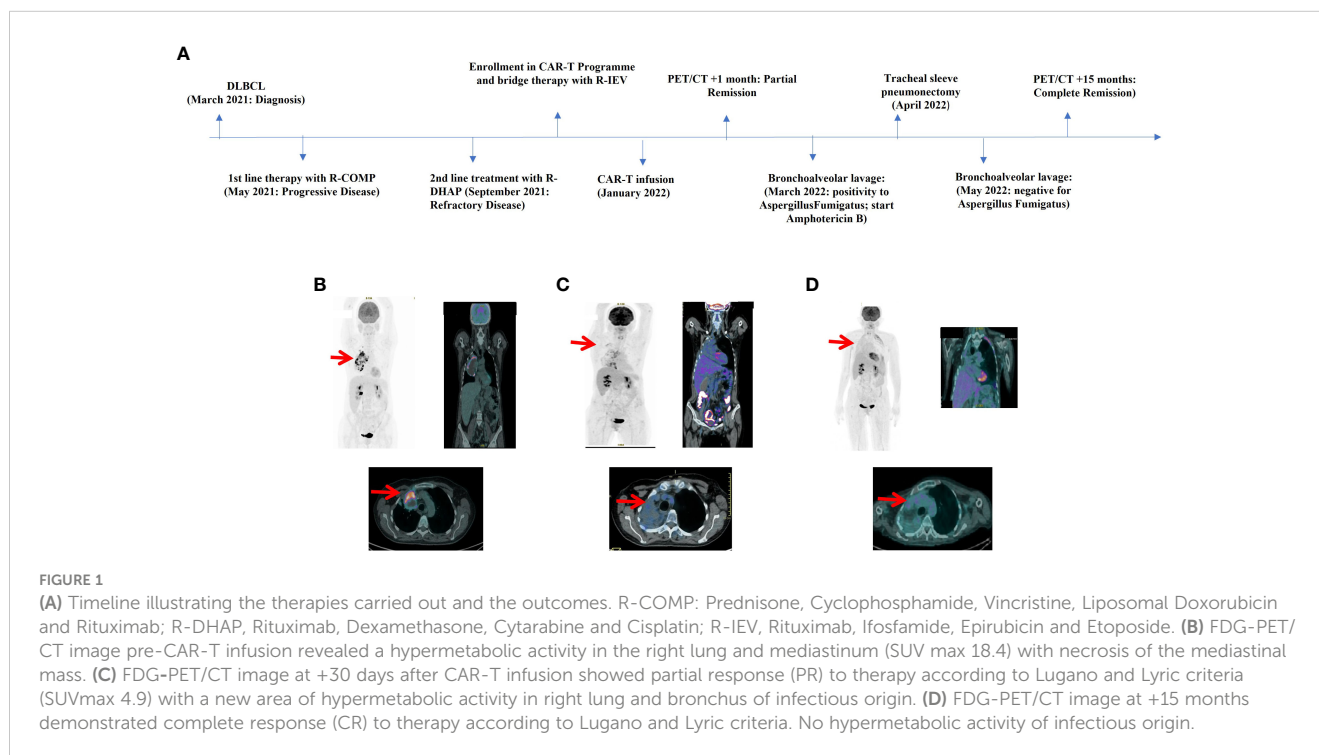

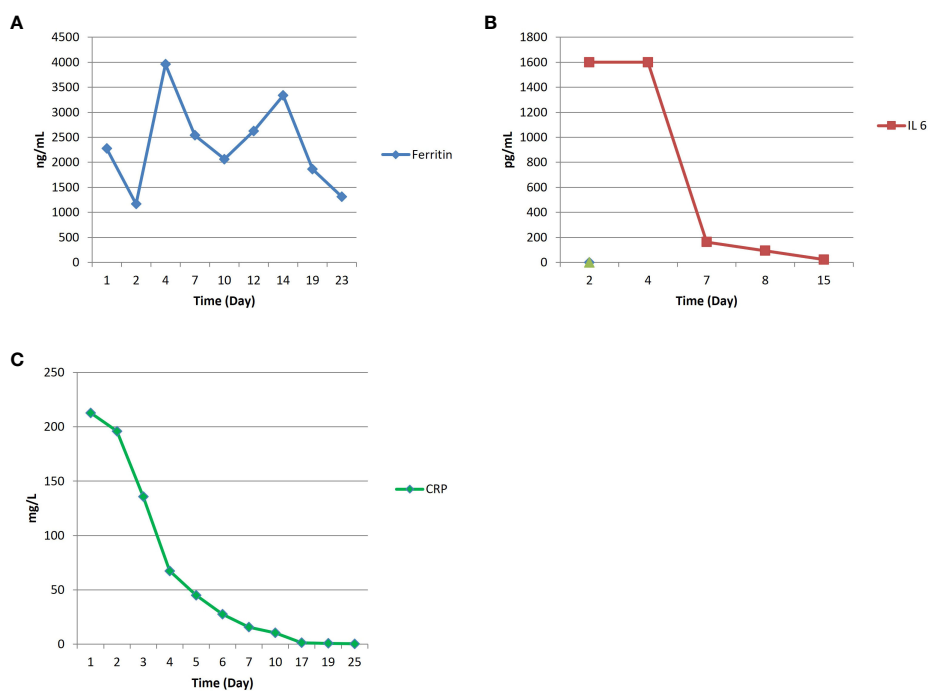

FIGURE 2
Monitoring of diagnostic CRS parameters including ferritin (A), IL-6 (B) and CRP (C).

bronchoscopic showed several endotracheal fungal vegetations and widespread necrosis of the right bronchus extending to the middle and superior lobes. No pathological findings in the left system. Bronchoscopic biopsies showed no malignancy but only fungal hyphae. We started amphotericin B empirically before the arrival of the result of the bronchoalveolar lavage and we continued it as it had worked by preventing infection in the contralateral lung. Droplet digital polymerase chain reaction (dd-PCR) analysis showed the presence of CAR-T DNA in the bronchoscopic material (allelic ratio 0.17%). CAR-T cells monitoring performed by flow cytometry analysis and ddPCR on peripheral blood showed a peak on day +11 from infusion (1800 CAR-T cell/ μ l; 2605 CAR-T cell/ μ l of gDNA at ddPCR). A right tracheal sleeve pneumonectomy was performed on day +60 in another institution (10). Monitoring showed negativization of CD3/CAR-T on day +170 by flow cytometry, when there was still positivity in ddPCR (5.9 cell/ μ l of gDNA) (Figure 3A). Analysis of naive (N), Central Memory (CM), Effector Memory (EM) and Effector Memory re-expressing CD45RA (TEMRA) CD3⁺CAR-T⁺ subsets showed a prevalent population of EM T cells (Figure 3B). Exhaustion markers (PD1, TIM3 and LAG3) examined in all CAR-T cell subsets up to day +50 showed a constant expression over the time of the PD1 with a reduction of the expression of TIM3 and LAG3 in comparison with infused cells (Figure 3C). The patient is now in Complete Remission (CR) at last PET/TC scan (+ 15 months) (Figure 1D). The patient is now enjoying her life and reports well-being.

Discussion and conclusions

Post CAR-T infectious complications occur with a frequency of 23% in the first month and 14% up to 3 months. Bacterial infections are the most frequent in the first month, while viral infections are the predominant ones after the first 30 days (8). Invasive fungal infections, on the other hand, are rare (1-7%) frequently life-threatening and are associated with severe neutropenia and CRS (8, 11). The risk factors for fungal infections are not completely defined in this cohort and therefore there is no consensus about the favored choice and duration of antifungal prophylaxis after CAR-T-cell therapy. Prolonged use of steroids remains the major infectious risk factor (12) due to the fact that steroids negatively regulate innate and adaptive immunity and also modulate the inflammatory response to different pathogens (13). No other additional risk factors for infections beyond prolonged neutropenia (ANC < 0.5 X 10⁹/L > 7 days) severe hypogammaglobulinaemia and disease localization in the right lung are present in our case. With several recommendations in place for CAR T-cell treatments, the appropriate management of infectious consequences remains a clinical challenge (14–20). It is not currently known whether certain subgroups of CAR-T-cell recipients may benefit from anti-mould prophylaxis. Guidelines suggest fluconazole or micafungin prophylaxis against *Candida* spp during neutropenia is a good approach (18). The CAR-HEMATOTOX score represents an effective and clinically feasible score to risk-stratify patients for hematological toxicity, infectious complications, and

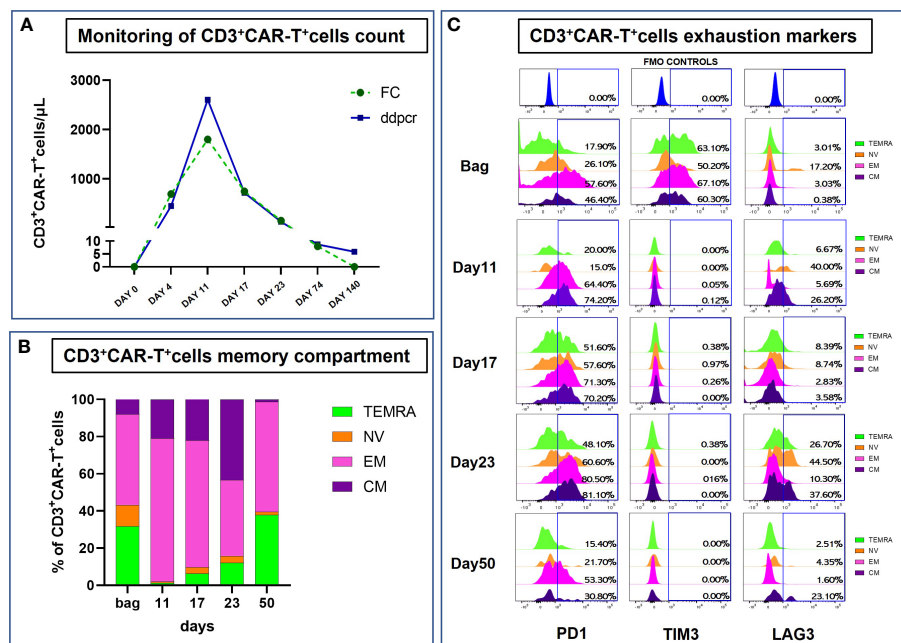

FIGURE 3

Monitoring of infused CART+CD3+ cells. (A) Analysis of CAR T+CD3+ cells from patient-derived peripheral blood (PB) samples collected at different timepoints after infusion using both ddPCR and Flow Cytometry (expressed as CAR-T cells/ μ L). (A) For Flow Cytometry absolute count, PB-samples were stained with the following antibodies, as recommended by manufacturer's instructions: anti-CD45 (clone: 2D1), anti-CD3 (clone: SK7), anti-CD4 (clone: RPA-T4), anti-CD8 (clone: RPA-T8), anti-CD19 (clone: SJ25C1) and anti-CD16/CD56 (clone: 3G8/NCAM16.2) from BD Biosciences (BD Biosciences, La Jolla, CA); anti-CD19CAR (130-129-550) from Miltenyi Biotec (Miltenyi Biotec, Bergisch Gladbach Germany). Fluorescence Minus One (FMO) controls were used to set the background signals and to identify and gate the positive CD19CAR+ cells population on total CD3+T cells. Data acquisition was performed using BD FACS Lyric™ instrument (BD Biosciences) and data were analyzed with the BD FACSuite™ software version 1.4 with predefined and optimized settings for CAR T-cell analysis. A total of 300 ng of DNA extracted from peripheral blood was used for digital droplet PCR (ddPCR) analysis for CAR-T+ cell detection. The CAR-T CD-19 test was used according to the specific protocol (dEXD88164642 Bio-Rad, Hercules, CA). (B, C) Flow cytometry analysis of CART+CD3+ cells Memory Compartment and Exhaustion markers from post-infusion bag to day+50 collected samples. Briefly, cells were labeled with the following set of antibodies: anti-CD19CAR (130-129-550), anti-PD-1 (clone: REA802) and anti-TIM-3 (clone: F38-2E2) from Miltenyi Biotec; anti-CD45 (clone: 2D1), anti-CD3 (clone: SK7), anti-CD4 (clone: RPA-T4), anti-CD8 (clone: RPA-T8), anti-CD197 (clone: 150503), 7-AAD, anti-CD45RA (clone: HI100), anti-LAG-3 (clone: T47-530), anti-CD25 (clone: 2A3) and anti-HLA-DR (clone: G46-6) from BD Biosciences. Data acquisition was performed using BD FACS ARIA III™ instrument (BD Biosciences) and data were analyzed with the BD FACSDiva™ software version 9.0.1.

clinical outcomes prior to lymphodepletion (7). Large multicenter prospective studies are required to establish best practice for prevention and management Invasive Fungal Infections (IFIs) in this susceptible population. Based on the superior efficacy of micafungin to that of fluconazole (21) we, as a policy of the center, have now included antifungal primary prophylaxis with micafungin as a standard treatment in the patient who underwent CAR-T therapy.

Data availability statement

The original contributions presented in the study are included in the article/supplementary material. Further inquiries can be directed to the corresponding author.

Ethics statement

The studies involving humans were approved by Hematology Unit Internal Review Board. The studies were conducted in accordance with the local legislation and institutional

requirements. The participants provided their written informed consent to participate in this study. Written informed consent was obtained from the individual(s) for the publication of any potentially identifiable images or data included in this article. Written informed consent was obtained from the participant/patient(s) for the publication of this case report.

Author contributions

EP: Investigation, Writing – original draft, Writing – review & editing, Data curation, Formal Analysis, Funding acquisition. PS: Data curation, Investigation, Writing – review & editing, Supervision. LC: Data curation, Investigation, Methodology, Writing – review & editing. FR: Data curation, Investigation, Methodology, Writing – review & editing. AD: Data curation, Investigation, Methodology, Writing – review & editing. GD: Data curation, Investigation, Writing – review & editing. RG: Formal Analysis, Methodology, Writing – review & editing. FG: Formal Analysis, Data curation, Writing – review & editing. GC: Methodology, Validation, Writing – review & editing. BF: Methodology, Formal Analysis, Writing – review & editing. SB:

Formal Analysis, Methodology, Data curation, Writing – review & editing. MD: Formal Analysis, Conceptualization, Funding acquisition, Investigation, Writing – original draft, Writing – review & editing.

Funding

The authors declare financial support was received for the research, authorship, and/or publication of this article. This work was supported by the Associazione Italiana contro le Leucemie-Linfomi e Mieloma (AIL), L'Aquila Section, Italy.

References

- Neelapu SS, Locke FL, Bartlett NL, Lekakis LJ, Miklos DB, Jacobson CA, et al. Axicabtagene ciloleucel CAR T-cell therapy in refractory large B-cell lymphoma. *N Engl J Med* (2017) 377(26):2531–44. doi: 10.1056/NEJMoa1707447
- Schuster SJ, Svoboda J, Chong EA, Nasta SD, Mato AR, Anak O, et al. Tisagenlecleucel in adult relapsed-refractory diffuse large B-cell lymphoma. *N Engl J Med* (2019) 380(1):45–56. doi: 10.1056/NEJMoa1804980
- June CH, Sedelain MS. Chimeric antigen receptor therapy. *N Engl J Med* (2018) 379(1):64–73. doi: 10.1056/NEJMra1706169
- Nahas G, Komanduri KV, Pereira D, Benjamin CL, Beitinjaneh A, Jimenez AM, et al. Persistent cytopenias after chimeric antigen receptor T-cell immunotherapy for CD19+ aggressive lymphoma: a single institution experience. *Biol Blood Marrow Transplant* (2019) 25:S180. doi: 10.1016/j.bbmt.2018.12.324
- Fried S, Avigdor A, Bielorai B, Meir A, Besser MJ, Schachter J, et al. Early and late hematological toxicity following CD19 CAR T cells. *Bone Marrow Transplant* (2019) 54(10):1643–50. doi: 10.1038/s41409-019-0487-3
- Little JS, Aleissa MM, Beluch K, Gonzalez-Bocco IH, Marty FM, Manne-Goehler J, et al. Low incidence of invasive fungal disease following CD19 chimeric antigen receptor T-cell therapy for non-Hodgkin lymphoma. *Blood Adv* (2022) 6(16):4821–30. doi: 10.1182/bloodadvances.2022007474
- Rejeski K, Perez A, Iacoboni G, Penack O, Bücklein V, Jentsch L, et al. The CAR-HEMATOTOX risk-stratifies patients for severe infections and disease progression after CD19 CAR-T in R-R LBCL. *J Immunother Cancer* (2022) 10(5):e004475. doi: 10.1136/jitc-2021-004475
- Park JH, Romero FA, Taur Y, Sadelain M, Brentjens RJ, Hohl TM, et al. Cytokine release syndrome grade as predictive marker for infections in patients with relapsed or refractory B-cell acute lymphoblastic leukemia treated with chimeric antigen receptor T cells. *Clin Infect Dis* (2018) 67(4):533–40. doi: 10.1093/cid/ciy152
- Cheson BD, Ansell S, Schwartz L, Gordon LI, Advani R, Jacene HA, et al. Refinement of the Lugano classification response criteria for lymphoma in the era of immunomodulatory therapy. *Blood* (2016) 128(21):2489–96. doi: 10.1182/blood-2016-05-718528
- Verzelletti V, Dell'Amore A, Busetto A, Rea F. Right tracheal sleeve pneumonectomy for complex pulmonary aspergilloma in a patient with diffuse large B-cell lymphoma. *Eur J Cardiothorac Surg* (2022) 62(5):ezac489. doi: 10.1093/ejcts/ezac489
- Hill JA, Li D, Hay KA, Green ML, Cherian S, Chen X, et al. Infectious complications of CD19-targeted chimeric antigen receptor-modified T-cell immunotherapy. *Blood* (2018) 131(1):121–30. doi: 10.1182/blood-2017-07-793760
- Haidar G, Dorritie K, Rafic F, Bogdanovich T, Nguyen MH, Palash S. Invasive mold infections after chimeric antigen receptor-modified t-cell therapy: a case series, review of the literature, and implications for prophylaxis. *Clin Infect Dis* (2020) 71(3):672–6. doi: 10.1093/cid/ciz1127
- Rejeski K, Kunz WG, Rudelius M, Buklein V, Blumenberg V, Schmidt C, et al. Severe *Candida glabrata* pancolitis and fatal *Aspergillus fumigatus* pulmonary infection in the setting of bone marrow aplasia after CD19-directed CAR T-cell therapy - a case report. *BMC Infect Dis* (2021) 21(1):121. doi: 10.1186/s12879-020-05755-4
- Cain DW, Cidlowski JA. Immune regulation by glucocorticoids. *Nat Rev Immunol* (2017) 17(4):233–47. doi: 10.1038/nri.2017.1
- Wudhikarn K, Palomba ML, Pennisi M, Garcia-Recio M, Flynn JR, Devlin SM, et al. Infection during the first year in patients treated with CD19 CAR T cells for diffuse large B cell lymphoma. *Blood Cancer J* (2020) 10(8):79. doi: 10.1038/s41408-020-00346-7
- Iacoboni G, Villacampa G, Martinez-Cibrian N, Bailén R, Lopez Corral L, Sanchez JM, et al. Real-world evidence of tisagenlecleucel for the treatment of relapsed or refractory large B-cell lymphoma. *Cancer Med* (2021) 10(10):3214–23. doi: 10.1002/cam4.3881
- Taplitz RA, Kennedy EB, Flowers CR. Antimicrobial prophylaxis for adult patients with cancer-related immunosuppression: ASCO and IDSA clinical practice guideline update summary. *J Oncol Pract* (2018) 14(11):692–5. doi: 10.1200/JOP.18.00366
- Yakoub-Agha I, Chabannon C, Bader P, Basak GW, Bonig H, Cicero F, et al. Management of adults and children undergoing chimeric antigen receptor T-cell therapy: best practice recommendations of the European Society for Blood and Marrow Transplantation (EBMT) and the Joint Accreditation Committee of ISCT and EBMT (JACIE). *Haematologica* (2020) 105(2):297–316. doi: 10.3324/haematol.2019.229781
- Bupha-Intr O, Haeusler G, Chee L, Thursky K, Slavin M, Teh B. CAR-T cell therapy and infection: a review. *Expert Rev Anti Infect Ther* (2021) 19(6):749–58. doi: 10.1080/14787210.2021.1855143
- Rejeski K, Subklewe M, Aljurf M, Bachy E, Balduzzi AC, Barba P, et al. Immune effector cell-associated hematotoxicity (ICAH): EHA/EBMT consensus grading and best practice recommendations. *Blood* (2023) 142:865–77. doi: 10.1182/blood.2023020578. blood.2023020578.
- Van Burik JAH, Ratanatharathorn V, Stepan DE, Miller CB, Lipton JH, Vesole DH, et al. Micafungin versus fluconazole for prophylaxis against invasive fungal infections during neutropenia in patients undergoing hematopoietic stem cell transplantation. *Clin Infect Dis* (2004) 39(10):1407–16. doi: 10.1086/422312

Conflict of interest

The authors declare that the research was conducted in the absence of any commercial or financial relationships that could be construed as a potential conflict of interest.

Publisher's note

All claims expressed in this article are solely those of the authors and do not necessarily represent those of their affiliated organizations, or those of the publisher, the editors and the reviewers. Any product that may be evaluated in this article, or claim that may be made by its manufacturer, is not guaranteed or endorsed by the publisher.