

REVIEW

# Single-stage procedure for the treatment of cholecysto-choledocolithiasis: a surgical procedures review

Aldo Bove Raffaella Maria Di Renzo Gino Palone Domenica Testa Valentina Malerba Giuseppe Bongarzoni

Department of Medicine, Dentistry and Biotechnology, University "G. d'Annunzio" of Chieti-Pescara, Chieti, Italy **Abstract:** While laparoscopic cholecystectomy is generally accepted as the treatment of choice for simple gallbladder stones, in cases in which common bile duct stones are also present, clinical and diagnostic elements, along with intraoperative findings, define the optimal means of treatment. All available options must be accessible to the surgical team which must necessarily be multidisciplinary and include a surgeon, an endoscopist, and a radiologist in order to identify the best option for a truly personalized surgery. This review describes the different techniques and approaches used based on distinctive recommendations and factors, according to the specific cases treated and the results achieved.

Keywords: bile duct clearance, cholecysto-choledocolithiasis, one-stage treatment

#### Introduction

The study of the anatomy of the biliary tract has always attracted the interest of numerous scientists, from Leonardo da Vinci to Abraham Vater (1790) although the first cholecystectomy was reported in 1882 by Langenbuc. The progress made in recent decades has completely changed surgical approaches, especially with the advent of endoscopic and laparoscopic surgery. Today, the treatment of gallstone disease often requires a multidisciplinary approach involving a surgeon, an endoscopist, and a radiologist.<sup>2</sup>

While laparoscopic cholecystectomy (LC) is the treatment of choice for gallbladder stones,<sup>3</sup> in those cases in which common bile duct (CBD) stones are also present (~10% of the overall cases) treatment options are still open to discussion.<sup>4,5</sup> During the last 20 years, CBD stones were treated through endoscopic retrograde cholangiopan-creatography (ERCP) which was proposed pre- or postcholecystectomy.<sup>6</sup> However, despite the good results, several issues did arise such as the number of unnecessary procedures (10%),<sup>7</sup> the not negligible complications' rate (between 0.8% and 11.1%),<sup>9</sup> and the mortality rate (between 0.1% and 3.3%).<sup>8-10</sup>

The rapid expansion of laparoscopic surgery also demonstrated that it was possible to resolve cholecysto-choledocolithiasis through a single-stage approach.<sup>11</sup> Indeed, there are currently two treatment options for gallbladder and CBD stones: a single- or double-stage procedure. Studies have shown that results are similar in terms of efficacy, morbidity, and mortality.<sup>12,13</sup>

However, it is now reported that single-stage treatment lowers costs with a shorter hospital stay and improves patient compliance. Additionally, the issue linked to the unexpected diagnosis of CBD stones remains, as the maximum accuracy of preoperative

Correspondence: Aldo Bove Department of Medicine, Dentistry and Biotechnology, University "G. d'Annunzio" of Chieti-Pescara, via de Vestini, 66100 Chieti, Italy Email above@unich.it studies only reaches 80%–90% of the overall cases. <sup>16</sup> There is also a possibility that the CBD stones pass through the papilla spontaneously. <sup>17</sup> Therefore, the single-stage treatment allows the clearance of unsuspected CBD stones. <sup>18</sup>

The single-stage approach is particularly interesting because it has not been standardized and presents various technical options with a varying degree of complexity, from both a manual and technological standpoint, which depend on the method used.

In this review, we describe all the technical options currently available for the laparoscopic removal of gallbladder and CBD stones in a single procedure and analyze the results obtained.

We assess the degree of complexity of the methods and the clinical indications and instruments required for the best approach in each individual case.

#### **Methods**

A complete clearance of the bile duct via a laparoscopic approach in a single session can be obtained using three techniques:

- trans-cystic laparoscopic bile duct clearance (TC-CBDE);
- laparoscopic common bile duct exploration (LCBDE); and
- rendezvous intraoperative endoscopic retrograde cholangiography (RV-IOERC).

# Intraoperative techniques TC-CBDE

LC was performed using four trocars. After preparing the cystic duct and visualizing the bile duct, a fifth trocar cholangiography (intraoperative cholangiography [IOC]) was introduced through a small incision of the cystic duct and the catheter was secured by a clip. Once the diagnosis of lithiasis of the bile duct was confirmed (through IOC), the catheter was removed and drainage was performed via trans-cystic washing, passing through the Dormia basket, the balloon, and using, if necessary, a 3 mm choledoscope. In some cases, because the trans-cystic pathway required pneumatic dilation of the sphincter of Oddi to facilitate the passage of stones, a trans-cystic drain was left in place and removed at a later stage. At the end of the procedure, an IOC was performed to confirm correct clearance. A subhepatic drainage was left in place (Figure 1).

#### **RV-IOERC**

Both procedures (single or double stage) were similar until the cholangiography demonstrated the presence of CBD

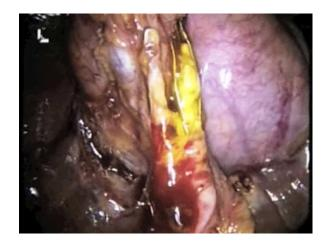

Figure I Trans-cystic clearance.

stones. At that point, we proceeded with the partial freeing of the gallbladder from the liver bed. The surgeon introduced a guide wire into the gallbladder while the endoscopist, without changing the patient's position, positioned the endoscope. Once the guide wire was confirmed to have reached the papilla, and the papilla was identified, the endoscopist extracted the guide wire and, using it as a guide, introduced the unit for the papillotomy, which was performed safely. The area was washed and the Dormia basket was employed. The surgeon withdrew the guide wire. At the end of the procedure, the endoscopist removed the gas previously introduced. A cholangiography was then performed to examine the drainage of the bile ducts. Finally, the surgeon completed the cholecystectomy (Figure 2).

#### **LCBDE**

The bile duct was prepared after confirming the presence of CBD stones. A vertical choledochotomy with a length of about 1–1.5 cm was performed. We proceeded with

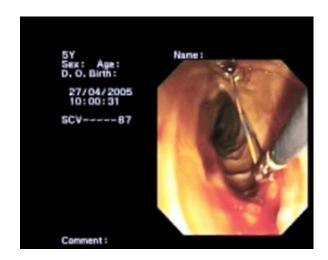

 $\textbf{Figure 2} \ \, \textbf{Intraoperative papillotomy with "rendezvous."}$ 

the clearance of the bile duct through washing and direct extraction of the stones. In the presence of impacted stones, a lithotripter was used. We evaluated the effectiveness of the clearance using a choledoscope. The choledochotomy was closed with a running suture after positioning a T-tube that was left in place for about 3 weeks and then removed after cholangiography. In certain cases, direct closure of the choledochotomy was proposed. The subhepatic drainage was left in place (Figure 3).

The confirmation of concomitant stones of the CBD was obtained intraoperatively by performing a cholangiography (IOC). There is a consensus on the execution of IOC only in suspected cases<sup>19</sup> and, although other methods can be used, they do not have the same sensitivity and specificity. Magnetic resonance cholangiopancreatography is the most sensitive, but has a significantly higher cost as well as a resolving power which cannot detect stones smaller than 0.5 cm.<sup>20</sup> The use of laparoscopic probes for intraoperative ultrasound studies was reported to produce very good results.<sup>21</sup> However, the use of this method is not very widespread because of its high costs.

Trans-cystic clearance is the most natural method to clear the bile duct. In the vast majority of cases, the stones migrate from the gallbladder and can therefore be removed via the same physiological course. This technique also respects the integrity of the sphincter of Oddi, particularly important in young patients.<sup>22</sup>

The success rate of the trans-cystic approach for the removal of CBD stones is around 75% of the cases treated.<sup>23</sup> One study reported a higher effectiveness of the method (85%–90%) with a rate conversion of 10%.<sup>24</sup> The mean operative time was 115±40 minutes.<sup>25</sup>

Long-term results are also positive with a minimum percentage (3.1%) of recurrence.<sup>26</sup> Obviously, trans-cystic clearance cannot be performed in the presence of stones with

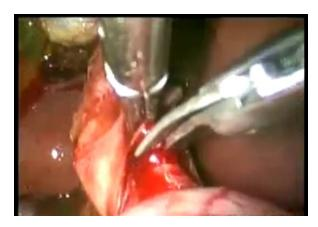

Figure 3 Laparoscopic choledochotomy.

a diameter >1 cm, although it was shown by Vracko and Wiechel that, in 90% of the cases, the diameter of the CBD stones did not exceed by >1 mm the diameter of the cystic duct.<sup>27</sup> Trans-cystic clearance requires experience and the use of suitable laparoscopic instruments such as the Dormia basket, the balloon catheter, and washings. Another instrument which is very useful is the choledoscope (3 mm) that is effective for the removal of the stones and in the assessment of complete clearance, although it remains difficult to examine the bile duct above the insertion of the cystic duct.

For this reason, IOC is advisable upon completion of surgery. The rate of major complications (bile leak) was 2.8%, while the minor complications were around 5%. The mortality rate was about 0%–1%. The average hospital stay was 48 hours.<sup>28,29</sup>

Failure of the trans-cystic approach was due to local inflammation and anatomical constraints, as well as due to the number and size of the stones.<sup>30</sup> Other risk factors were jaundice and comorbidity.<sup>31</sup>

There are other technical aids which are useful in transcystic clearance: in the presence of small stones (<0.6 cm), some authors undertook trans-cystic pneumatic dilation of the papilla to facilitate the expulsion of the stones.<sup>32</sup>

The RV-IOERC method was reported to be particularly indicated in bile duct clearance. It is important to adequately define this technique because the guide wire used in the "rendezvous" distinguishes this method from simple papillotomy. As reported by La Greca et al, not everyone uses this technique, but many perform a simple intraoperative papillotomy after LC.<sup>33</sup> For this reason, it is difficult to compare the various reported results. Many reports, however, showed the superiority of this method compared to the double-stage approach.<sup>34</sup>

This technique also reduced the incidence of post-ERCP pancreatitis.<sup>35</sup> In RV-IOERC, the sphincter of Oddi is destroyed; this can have important consequences in young patients.<sup>36</sup>

The duration of the endoscopic portion of RV-IOERC varied between 9 and 82 minutes (mean 35 minutes) and, of course, the presence of an endoscopist in the operating room was necessary. The success rate was very high (92.3%) with reduction of the hospital stay.<sup>37</sup> Certainly, in the presence of concomitant stenosis of the sphincter of Oddi, RV-IOERC becomes an absolute indication.

The complication rate was on average 5.1% with a conversion rate of 4.7% and recurrence rate of 1%.<sup>38</sup>

In cases in which a combined laparoscopic–endoscopic approach is used, when papillotomy is performed before or after the LC, it is necessary to change the position of the patient with a further loss of time.<sup>39</sup>

The direct approach to the bile duct through choledochotomy must be reserved in cases of a CBD caliber >1 cm, thickened walls, and in the presence of numerous stones having a diameter >1 cm.<sup>40</sup> This method is technically more difficult, with a longer operative time,<sup>41</sup> but it maintains the integrity of the sphincter of Oddi. The choledoscope proved useful also in this approach as it allowed the inspection of the intrahepatic bile ducts. With this method, the percentage of success was high (96.7%) with a rate of postoperative bile leak of 3.3% and reduced complications (8%).<sup>42</sup>

The closure of a choledochotomy requires the positioning of a T-tube sec Kehr which is removed after about 3 weeks. This technique has recently been replaced by the proposal of direct closure of the CBD. Many reports showed that this approach was safe and reduced both operative time and hospital stay. 43,44 Factors that negatively affected the results were jaundice and comorbidities with a conversion rate of 8.3%. Postoperative hospital stay varied between 3 and 12 days and depended on the use of a T-tube and on complications. 45

#### **Discussion**

A consensus in the optimal treatment of gallbladder and bile duct stones has not been reached. Normally, symptoms (which include pain, jaundice, and cholangitis, along with the presurgical workup) lead to a diagnosis. In some cases, however, the discovery of CBD stones can be a fortuitous finding during LC. The first issue is whether or not to treat the CBD stones even if they are asymptomatic.

Although it was reported that approximately one third of the stones with a diameter <6 mm pass spontaneously, <sup>17</sup> there are no highly indicative prognostic factors to quantify this possibility. Therefore, as stated in the European Association of Endoscopic Surgery consensus, all cases of bile duct stones discovered during LC should be treated. <sup>46</sup>

Another preliminary aspect that must be clarified is how to diagnose CBD stones. Performing a routine IOC in all patients who undergo LC is not recommended since it will not reduce the lesions of the bile ducts and asymptomatic gallbladder stones are rare.<sup>47</sup> There is no unanimous consensus and some authors report a minor incidence of biliary lesion with the routine use of IOC.<sup>48</sup> Therefore, we propose IOC only in suspected cases, also because it is more sensitive than preoperative magnetic resonance cholangiography.<sup>49</sup> Intraoperative ultrasound is another reliable and sensitive method although it is not widespread due to its high cost and a long learning curve.<sup>50</sup>

When a diagnosis of cholecysto-choledocolithiasis has been confirmed, treatment must be chosen. There are many possibilities to obtain complete clearance. In the past, the treatment of choice was a sequential two-step procedure in which clearance was achieved by performing an ERCP first and an LC later. This is currently still the most widespread method<sup>51</sup> and can produce good results. However, we must remember the high number of unnecessary tests and the nonnegligible increase in major complications and mortality.<sup>52</sup> The consequences linked to the loss of function of the sphincter of Oddi are also relevant.<sup>53</sup>

The expanding skills in laparoscopic surgery have made it possible to treat gallbladder and bile duct stones in a single step. In recent years, this method has attracted considerable attention. The advantages are a reduction in cost and better patient compliance.<sup>54</sup>

In this review, single-stage management methods of CBD stones are described, evaluating indications, results, and technical and organizational complexity. Trans-cystic clearance is the simplest approach and is recommended in the majority of cases. <sup>55</sup> It has clear indications regarding the size and number of stones and requires a good laparoscopic technique and a minimum organizational commitment. <sup>56</sup> It yields good results also in the case of acute cholecystitis. <sup>57</sup> When trans-cystic clearance cannot be performed, two techniques can be used: direct access to the CBD and RV-IOERC.

Both are methods that require a greater amount of time.<sup>58</sup> Laparoscopic choledochotomy is technically more difficult,<sup>59</sup> while RV-IOERC requires the presence of an endoscopist and therefore considerably more organization.<sup>60</sup>

Even with these methods there are absolute indications: in the case of concomitant papillary stenosis, RV-IOERC is more indicated, while in the presence of stones that are larger than 1 cm and a dilated CBD, choledochotomy is preferable.

There are very few studies that compare these techniques. Another difficulty stems from the nonuniform terminology used in the literature: often in intraoperative papillotomy, the guide wire is not used.<sup>39</sup> Additionally, with the term "CBD exploration," it is not clear if access is trans-cystic or through a choledochotomy.<sup>61</sup>

Undoubtedly, the methods used require specific technical skills that cannot be extended to all centers without proper training. In particular, the method of rendezvous involves the presence of an endoscopist in the operating room and this is difficult to arrange in many centers.

Hong et al compared the laparoscopic exploration of the bile duct with intraoperative papillotomy and did not find differences in terms of surgical time, postoperative complications, retained CBD stones, and hospital stay.<sup>61</sup> In a review by La Greca et al, RV-IOERC appeared to decrease the risk of residual stones compared to choledochotomy.<sup>38</sup> In a study by ElGeidie et al, two groups of patients underwent either intraoperative papillotomy or direct clearance of the biliary tract yielding equivalent results in terms of success rate, surgical time, and hospital stay.<sup>62</sup> In our work, we compared the trans-cystic clearance with RV-IOERC and did not find differences in terms of success rate and postoperative complications. However, the surgical time was significantly longer and the cost was higher in the group who underwent RV-IOERC.<sup>63</sup>

In general, trans-cystic access to the bile duct is the method most widely used especially in Western countries, while in Eastern countries this approach is restricted to a few cases, probably due to a difference in the natural progression of the disease.<sup>65</sup>

Direct approach to the bile duct is technically more difficult, resulting in increased intraoperative time and hospital stay, especially when a T-tube is used. 66 Several studies have, however, reported that it was possible to use a direct closure of the CBD to save time. 67 There are conditions in which the use of a T-tube is essential, for example, when the diameter of the CBD is <1 cm, the walls are thin, and the biliary outflow

is uncertain. In the various reported cases, the percentage of choledochotomy that is closed earlier than expected is about 30%–40% of the total. 55 However, as indicated by Cochrane in 2013, multiple randomized trials with long-term results are required in order to exclude complications such as biliary stricture or recurrence. 67

A multicenter study should be used to evaluate preoperative conditions indicating which technique is the most appropriate for that specific clinical case, also because the centers do not always have at their disposal all available methods.

RV-IOERC is the treatment that requires the most organization and is therefore not very widespread.<sup>39</sup> The success rate is greater and the number of complications is reduced compared to sequential treatment.<sup>69,70</sup> Jaundice and the presence of comorbidities are negative factors in this technique.<sup>71,72</sup> Close cooperation between the surgeon and the endoscopist is absolutely necessary. This approach reduces the risk of the destruction of the sphincter of Oddi in young patients.

The treatment in a single step of the gallbladder and bile duct stones includes several techniques that together allow the treatment of almost all cases.<sup>72</sup> The degree of technical

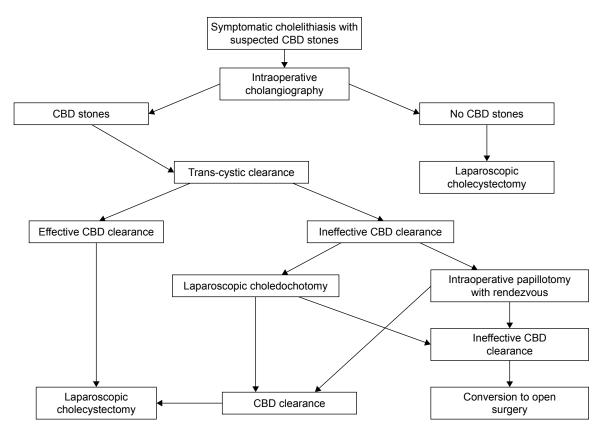

Figure 4 Flowchart for the treatment of cholecysto-choledocolithiasis.

Abbreviation: CBD, common bile duct.

difficulty and organizational requirements undoubtedly vary among the various techniques and the most suitable approach to treat each individual case should be chosen. It is very difficult to compare the different techniques because the reported cases are not homogeneous and often report different methods.

The clinical and diagnostic characteristics, along with intraoperative findings, define the ideal technique to be used, as shown in a flowchart (Figure 4).

A team that intends to treat cholecysto-choledocolithiasis should ideally work and cooperate closely with interdisciplinary collaborations. In other words, the surgeon should collaborate closely with an endoscopist and a radiologist.

The approach in a single step is therefore the method of choice in the treatment of gallbladder and CBD stones and all available options must be accessible to the surgical team. Subsequent studies should indicate the predictive parameters in order to choose the best option for a truly personalized surgery.

#### **Disclosure**

The authors report no conflict of interests in this work.

#### References

- Glenn F, Grafe WR Jr. Historical events in biliary tract surgery. Arch Surg. 1966;93(5):848–852.
- Fletcher DR. Changes in the practice of biliary surgery and ERCP during the introduction of laparoscopic cholecystectomy to Australia: their possible significance. Aust N Z J Surg. 1994;64(2):75–80.
- Cervantes J, Rojas G, Anton J. Changes in gallbladder surgery: comparative study 4 years before and 4 years after laparoscopic cholecystectomy. World J Surg. 1997;21(2):201–204.
- Attili AF, Carulli N, Roda E, et al. Epidemiology of gallstone disease in Italy: prevalence data of the Multicenter Italian Study on Cholelithiasis (M.I.COL.). Am J Epidemiol. 1995;141(2):158–165.
- Martin DJ, Vernon DR, Toouli J. Surgical versus endoscopic treatment of bile duct stones. Cochrane Database Syst Rev. 2006;2:CD003327.
- Cisek PL, Greaney GC. The role of endoscopic retrograde cholangiopancreatography with laparoscopic cholecystectomy in the management of choledocholithiasis. Am Surg. 1994;60(10):772–776.
- Loperfido S, Angelini G, Benedetti G, et al. Major early complications from diagnostic and therapeutic ERCP: a prospective multicenter study. *Gastrointest Endosc.* 1998;48(1):1–10.
- Cotton PB, Lehman G, Vennes J, et al. Endoscopic sphincterotomy complications and their management: an attempt at consensus. *Gastrointest Endosc.* 1991;37(3):383–393.
- Salminen P, Laine S, Gullichsen R. Severe and fatal complications after ERCP: analysis of 2555 procedures in a single experienced center. Surg Endosc. 2008;22(9):1965–1970.
- Siiki A, Tamminen A, Tomminen T, Kuusanmäki P. ERCP procedures in a Finnish community hospital: a retrospective analysis of 1207 cases. Scand J Surg. 2012;101(1):45–50.
- Petelin JB. Laparoscopic common bile duct exploration. Surg Endosc. 2003;17(11):1705–1715.
- Alexakis N, Connor S. Meta-analysis of one-vs. two-stage laparoscopic/ endoscopic management of common bile duct stones. HPB (Oxford). 2012:14(4):254–259.
- Lu J, Cheng Y, Xiong XZ, Lin YX, Wu SJ, Cheng NS. Two-stage vs single-stage management for concomitant gallstones and common bile duct stones. World J Gastroenterol. 2012;18(24):3156–3166.

- Topal B, Vromman K, Aerts R, Verslype C, Van Steenbergen W, Penninckx F. Hospital cost categories of one-stage versus two-stage management of common bile duct stones. Surg Endosc. 2010;24(2):413–416.
- Rogers SJ, Cello JP, Horn JK, et al. Prospective randomized trial of LC+LCBDE vs ERCP/S+LC for common bile duct stone disease. *Arch Surg.* 2010;145(1):28–33.
- Shiozawa S, Tsuchiya A, Kim DH, et al. Useful predictive factors of common bile duct stones prior to laparoscopic cholecystectomy for gallstones. *Hepatogastroenterology*, 2005;52(66):1662–1665.
- Collins C, Maguire D, Ireland A, Fitzgerald E, O'Sullivan GC. A prospective study of common bile duct calculi in patients undergoing laparoscopic cholecystectomy: natural history of choledocholithiasis revisited. *Ann Surg.* 2004;239(1):28–33.
- Phillips EH, Toouli J, Pitt HA, Soper NJ. Treatment of common bile duct stones discovered during cholecystectomy. *J Gastrointest Surg*. 2008;12(4):624–628.
- Horwood J, Akbar F, Davis K, Morgan R. Prospective evaluation of a selective approach to cholangiography for suspected common bile duct stones. *Ann R Coll Surg Engl.* 2010;92(3):206–210.
- Richard F, Boustany M, Britt LD. Accuracy of magnetic resonance cholangiopancreatography for diagnosing stones in the common bile duct in patients with abnormal intraoperative cholangiograms. *Am J Surg.* 2013;205(4):371–373.
- Machi J, Oishi AJ, Tajiri T, Murayama KM, Furumoto NL, Oishi RH. Routine laparoscopic ultrasound can significantly reduce the need for selective intraoperative cholangiography during cholecystectomy. *Surg Endosc.* 2007;21(2):270–274.
- Tanaka M, Takahata S, Konomi H, et al. Long-term consequence of endoscopic sphincterotomy for bile duct stones. *Gastrointest Endosc*. 1998;48(5):465–469.
- Nathanson LK, O'Rourke NA, Martin IJ, et al. Postoperative ERCP versus laparoscopic choledochotomy for clearance of selected bile duct calculi: a randomized trial. *Ann Surg.* 2005;242(2):188–192.
- Karvounis E, Griniatsos J, Arnold J, Atkin G, Isla AM. Why does laparoscopic common bile duct exploration fail? *Int Surg.* 2006;91(2): 90–93.
- Lyass S, Phillips EH. Laparoscopic transcystic duct common bile duct exploration. Surg Endosc. 2006;20(Suppl 2):S441–S445.
- Paganini AM, Guerrieri M, Sarnari J, et al. Thirteen years' experience with laparoscopic transcystic common bile duct exploration for stones. Effectiveness and long-term results. Surg Endosc. 2007;21(1):34–40.
- Vracko J, Wiechel KL. How often might a trans-cystic-duct stone extraction be feasible? Surg Endosc. 1998;12(1):12–15.
- Hanif F, Ahmed Z, Samie MA, Nassar AH. Laparoscopic transcystic bile duct exploration: the treatment of first choice for common bile duct stones. Surg Endosc. 2010;24(7):1552–1556.
- Rojas-Ortega S, Arizpe-Bravo D, Marín López ER, Cesin-Sánchez R, Roman GR, Gómez C. Transcystic common bile duct exploration in the management of patients with choledocholithiasis. *J Gastrointest Surg*. 2003;7(4):492–496.
- Cuschieri A. Ductal stones: pathology, clinical manifestations, laparoscopic extraction techniques, and complications. *Semin Laparosc Surg.* 2000;7(4):246–261.
- Strömberg C, Nilsson M, Leijonmarck CE. Stone clearance and risk factors for failure in laparoscopic transcystic exploration of the common bile duct. Surg Endosc. 2008;22(5):1194–1199.
- Masoni L, Mari FS, Pietropaolo V, Onorato M, Meucci M, Brescia A. Laparoscopic treatment for unsuspected common bile duct stones by transcystic sphincter of Oddi pneumatic balloon dilation and pressure-washing technique. World J Surg. 2013;37(6):1258–1262.
- La Greca G, Barbagallo F, Di Blasi M, et al. Laparo-endoscopic "Rendezvous" to treat cholecysto-choledocolithiasis: effective, safe and simplifies the endoscopist's work. World J Gastroenterol. 2008; 14(18):2844–2850.
- Jones M, Johnson M, Samourjian E, Schlauch K, Ozobia N. ERCP and laparoscopic cholecystectomy in a combined (one-step) procedure: a random comparison to the standard (two-step) procedure. *Surg Endosc*. 2013;27(6):1907–1912.

- Arezzo A, Vettoretto N, Famiglietti F, Moja L, Morino M. Laparoendoscopic rendezvous reduces perioperative morbidity and risk of pancreatitis. Surg Endosc. 2013;27(4):1055–1060.
- Wu SD, Zhang ZH, Li DY, et al. Nitroester drug's effects and their antagonistic effects against morphine on human sphincter of Oddi motility. World J Gastroenterol. 2005;11(15):2319–2323.
- Tzovaras G, Baloyiannis I, Zachari E, et al. Laparoendoscopic rendezvous versus preoperative ERCP and laparoscopic cholecystectomy for the management of cholecysto-choledocholithiasis: interim analysis of a controlled randomized trial. *Ann Surg.* 2012;255(3):435–439.
- La Greca G, Barbagallo F, Sofia M, Latteri S, Russello D. Simultaneous laparoendoscopic rendezvous for the treatment of cholecystocholedocholithiasis. Surg Endosc. 2010;24(4):769–780.
- Rábago LR, Vicente C, Soler F, et al. Two-stage treatment with preoperative endoscopic retrograde cholangiopancreatography (ERCP) compared with single-stage treatment with intraoperative ERCP for patients with symptomatic cholelithiasis with possible choledocholithiasis. *Endoscopy*. 2006;38(8):779–786.
- Berthou JC, Drouard F, Charbonneau P, Moussalier K. Evaluation of laparoscopic management of common bile duct stones in 220 patients. Surg Endosc. 1998;12(1):16–22.
- 41. Lilly MC, Arregui ME. A balanced approach to choledocholithiasis. Surg Endosc. 2001;15(5):467–472.
- Khaled YS, Malde DJ, de Souza C, Kalia A, Ammori BJ. Laparoscopic bile duct exploration via choledochotomy followed by primary duct closure is feasible and safe for the treatment of choledocholithiasis. Surg Endosc. 2013;27(11):4164–4170.
- Chen CC, Wu SD, Tian Y, Siwo EA, Zeng XT, Zhang GH. Sphincter of Oddi-preserving and T-tube-free laparoscopic management of extrahepatic bile duct calculi. World J Surg. 2011;35(10):2283–2289.
- 44. Yin Z, Xu K, Sun J, et al. Is the end of the T-tube drainage era in laparoscopic choledochotomy for common bile duct stones is coming? A systematic review and meta-analysis. *Ann Surg.* 2013;257(1):54–66.
- 45. Ye X, Hong X, Ni K, Teng X, Xie K. Preoperative factors predicting poor outcomes following laparoscopic choledochotomy: a multivariate analysis study. *Can J Surg*. 2013;56(4):227–232.
- 46. Scientific Committee of the European Association for Endoscopic Surgery (EAES). Diagnosis and treatment of common bile duct stones (CBDS). Results of a consensus development conference. Surg Endosc. 1998;12(6):856–864.
- Ford JA, Soop M, Du J, Loveday BP, Rodgers M. Systematic review of intraoperative cholangiography in cholecystectomy. *Br J Surg*. 2012; 99(2):160–167.
- Slim K, Martin G. Does routine intra-operative cholangiography reduce the risk of biliary injury during laparoscopic cholecystectomy? An evidence-based approach. J Visc Surg. 2013;150(5):321–324.
- Buddingh KT, Nieuwenhuijs VB, van Buuren L, Hulscher JB, de Jong JS, van Dam GM. Intraoperative assessment of biliary anatomy for prevention of bile duct injury: a review of current and future patient safety interventions. *Surg Endosc.* 2011;25(8):2449–2461.
- Brown LM, Rogers SJ, Cello JP, Brasel KJ, Inadomi JM. Cost-effective treatment of patients with symptomatic cholelithiasis and possible common bile duct stones. J Am Coll Surg. 2011;212(6):1049–1060. e1–e7.
- Phillips EH, Liberman M, Carroll BJ, Fallas MJ, Rosenthal RJ, Hiatt JR.
   Bile duct stones in the laparoscopic era. Is preoperative sphincterotomy necessary? *Arch Surg.* 1995;130(8):880–885; discussion 885–886.
- Bergman JJ, van der Mey S, Rauws EA, et al. Long-term follow-up after endoscopic sphincterotomy for bile duct stones in patients younger than 60 years of age. *Gastrointest Endosc.* 1996;44(6):643–649.
- Bansal VK, Misra MC, Garg P, Prabhu M. A prospective randomized trial comparing two-stage versus single-stage management of patients with gallstone disease and common bile duct stones. *Surg Endosc.* 2010; 24(8):1986–1989.

- Berthou JCH, Dron B, Charbonneau P, Moussalier K, Pellissier L. Evaluation of laparoscopic treatment of common bile duct stones in a prospective series of 505 patients: indications and results. *Surg Endosc.* 2007; 21(11):1970–1974.
- Bove A, Bongarzoni G, Palone G, et al. Why is there recurrence after transcystic laparoscopic bile duct clearance? Risk factor analysis. Surg Endosc. 2009;23(7):1470–1475.
- Chiarugi M, Galatioto C, Decanini L, et al. Laparoscopic transcystic exploration for single-stage management of common duct stones and acute cholecystitis. Surg Endosc. 2012;26(1):124–129.
- Saccomani G, Durante V, Magnolia MR, et al. Combined endoscopic treatment for cholelithiasis associated with choledocholithiasis. Surg Endosc. 2005;19(7):910–914.
- Salm R, Waninger J, Matern U, Farthmann EH. [Laparoscopic techniques in therapy of choledocholithiasis]. *Chirurg*. 1994;65(5):418–423. German.
- Meyer C, Le JV, Rohr S, Duclos B, Reimund JM, Baumann R. Management of common bile duct stones in a single operation combining laparoscopic cholecystectomy and peroperative endoscopic sphincterotomy. *J Hepatobiliary Pancreat Surg*. 2002;9(2):196–200.
- Tinoco R, Tinoco A, El-Kadre L, Peres L, Sueth D. Laparoscopic common bile duct exploration. *Ann Surg.* 2008;247(4):674

  –679.
- Hong DF, Xin Y, Chen DW. Comparison of laparoscopic cholecystectomy combined with intraoperative endoscopic sphincterotomy and laparoscopic exploration of the common bile duct for cholecystocholedocholithiasis. Surg Endosc. 2006;20(3):424–427.
- ElGeidie AA, ElShobary MM, Naeem YM. Laparoscopic exploration versus intraoperative endoscopic sphincterotomy for common bile duct stones: a prospective randomized trial. *Dig Surg*. 2011;28(5–6): 424–431.
- Bove A, Di Renzo RM, Palone G, et al. A comparative study of minimally invasive treatment of cholecystocholedocholithiasis. *Am Surg.* 2013;79(3):E108–E110.
- Chander J, Vindal A, Lal P, Gupta N, Ramteke VK. Laparoscopic management of CBD stones: an Indian experience. Surg Endosc. 2011;25(1): 172–181.
- Lezoche E, Paganini AM. Technical considerations and laparoscopic bile duct exploration: transcystic and choledochotomy. *Semin Laparosc Surg*. 2000;7(4):262–278.
- Wu X, Yang Y, Dong P, et al. Primary closure versus T-tube drainage in laparoscopic common bile duct exploration: a meta-analysis of randomized clinical trials. *Langenbecks Arch Surg.* 2012;397(6):909–916.
- Gurusamy KS, Koti R, Davidson BR. T-tube drainage versus primary closure after laparoscopic common bile duct exploration. *Cochrane Database Syst Rev.* 2013;6:CD005641.
- Swahn F, Regnér S, Enochsson L, et al. Endoscopic retrograde cholangiopancreatography with rendezvous cannulation reduces pancreatic injury. World J Gastroenterol. 2013;19(36):6026–6034.
- Gurusamy KS, Sahay SJ, Burroughs AK, Davidson BR. Systematic review and meta-analysis of intraoperative versus preoperative endoscopic sphincterotomy in patients with gallbladder and suspected common bile duct stones. *Br J Surg*. 2011;98(7):908–916.
- Tricarico A, Cione G, Sozio M, et al. Endolaparoscopic rendezvous treatment: a satisfying therapeutic choice for cholecystocholedocolithiasis. Surg Endosc. 2002;16(4):585–588.
- Noble H, Whitley E, Norton S, Thompson M. A study of preoperative factors associated with a poor outcome following laparoscopic bile duct exploration. Surg Endosc. 2011;25(1):130–139.
- Li MK, Tang CN, Lai EC. Managing concomitant gallbladder stones and common bile duct stones in the laparoscopic era: a systematic review. *Asian J Endosc Surg.* 2011;4(2):53–58.

Bove et al Dovepress

#### Therapeutics and Clinical Risk Management

## Publish your work in this journal

Therapeutics and Clinical Risk Management is an international, peerreviewed journal of clinical therapeutics and risk management, focusing on concise rapid reporting of clinical studies in all therapeutic areas, outcomes, safety, and programs for the effective, safe, and sustained use of medicines. This journal is indexed on PubMed Central, CAS, EMBase, Scopus and the Elsevier Bibliographic databases. The manuscript management system is completely online and includes a very quick and fair peer-review system, which is all easy to use. Visit http://www.dovepress.com/testimonials.php to read real quotes from published authors.

 $\textbf{Submit your manuscript here:} \ \texttt{http://www.dovepress.com/therapeutics-and-clinical-risk-management-journal}$ 

### Dovepress